Haemorrhage Control During Bronchoscopy

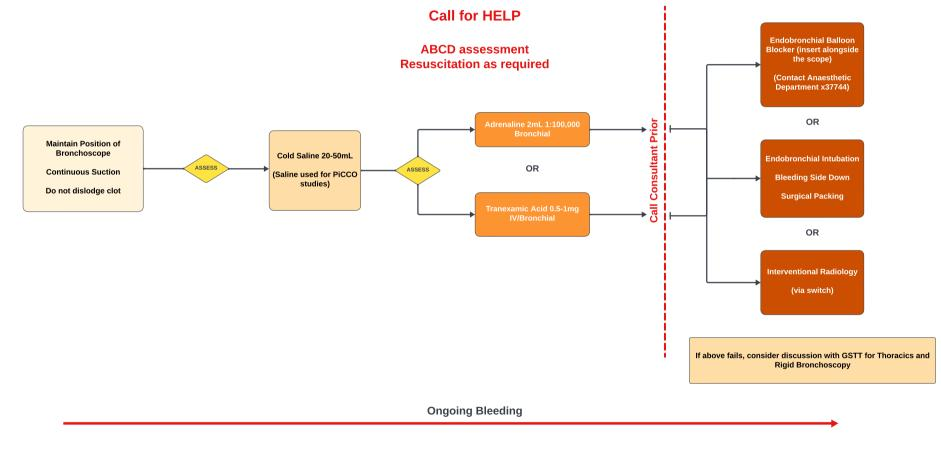

Once bleeding controlled clear contralateral airway of blood